Abdulmalik H (2018) Simultaneous bilateral nephrectomy and living donor kidney transplantation for autosomal dominant polycystic kidney disease, a single center experience

Images

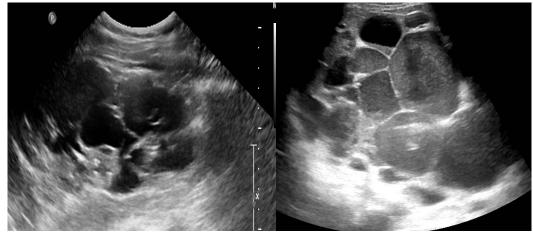

Ultrasonography Right PCKD

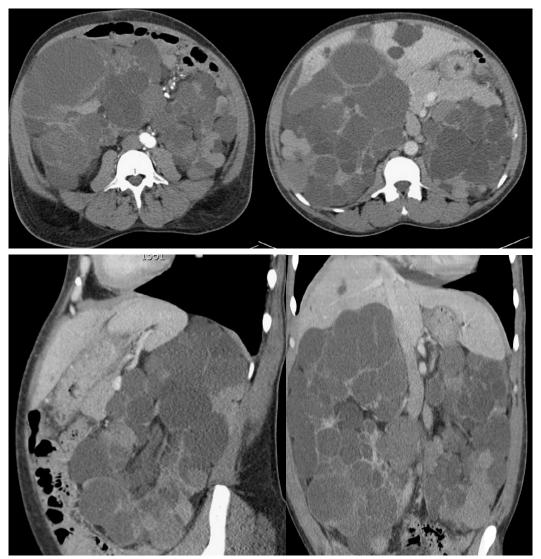

CT Scan PCKD

Abdulmalik H (2018) Simultaneous bilateral nephrectomy and living donor kidney transplantation for autosomal dominant polycystic kidney disease, a single center experience

Intraoperative Images

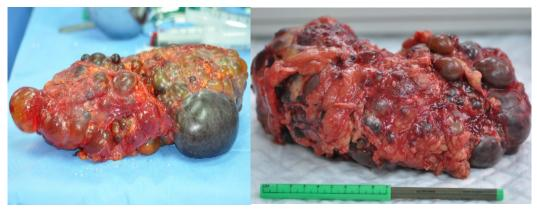

Left kidney 31x18cm. Weight 2.68 Kg Right kidney 21x14 cm. Weight 1.29 kg

Copyright: ©2018 Abdulmalik H. This is an open-access article distributed under the terms of the Creative Commons Attribution License, which permits unrestricted use, distribution, and reproduction in any medium, provided the original author and source are credited.